Patient Information		GEISINGER MEDICAL LABORATORIES
Name: **TEST, ADAM J**		
DOB (AGE) Sex: 11/25/1935 (73) M	Billing #: 5456411845	
MRN (Client MRN):	Order #:	

Client Information	Specimen Information	
Location: KC1A	Collected Date: 7/23/2009	Accession #: **S09-357**
Copy To: TEST ADT Doctor	Accession Date: 7/23/2009	Client Case #:
Outside Client.:	Reported Date: 7/24/2009	Report Type: Final Report
	Submitting: - Dr Testing	

SURGICAL PATHOLOGY DIAGNOSIS

Electronically Signed Out: Steven C. Meschter, M.D. - GMC Lab

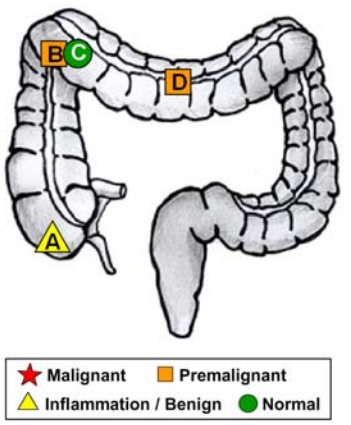

A. Cecum, polyp, polypectomy:
- Hyperplastic polyp, no evidence of dysplasia.

B. Colon at hepatic flexure, polyp, polypectomy:
- Tubular adenoma, no evidence of high grade dysplasia

C. Colon at hepatic flexure, stalk of polyp, biopsy:
- Benign colonic mucosa, no evidence of dysplasia

D. Transverse colon, polyp, biopsy:
- Tubular adenoma, no evidence of high grade dysplasia

Clinical History

Pre-op diagnosis: Family history of colon polyps.
Post-op diagnosis: Polyps of cecum, hepatic flexure, transverse colon.

Gross Description

Grossed:	Grossed By: Lonson Nash, PA	Gross Status:

A: The specimen is received in formalin labeled polyp of cecum consisting of a fragment of tan tissue measuring 0.2 cm in greatest dimension. The specimen is placed in a biopsy bag and entirely submitted in cassette A1.
B: The specimen is received in formalin labeled polyp hepatic flexure consisting of a fragment of tan tissue measuring 0.4 cm in greatest dimension. The specimen is placed in a biopsy bag and entirely submitted in cassette B1.
C: The specimen is received in formalin labeled biopsy stalk of polyp hepatic flexure consisting of three fragments of tan tissue that range from less than 0.1 cm to 0.5 cm in greatest dimension placed in a biopsy bag and entirely submitted in cassette C1.
D: The specimen is received in formalin labeled polyp transverse colon consisting of a fragment of tan tissue measuring 0.6 cm in greatest dimension. The specimen is placed in a biopsy bag and entirely submitted in cassette D1. BS

CPT Code(s): A: 88305; B: 88305; C: 88305; D: 88305

Conrad Schuerch,MD.♦Medical Director♦Geisinger Medical Center Laboratory♦100 N. Academy Ave♦Danville, Pa. 17822-0131♦800-695-6491
Geisinger Wyoming Valley Medical Center Laboratory, 1000 E. Mtn. Dr. Wilkes-Barre, Pa. 18711